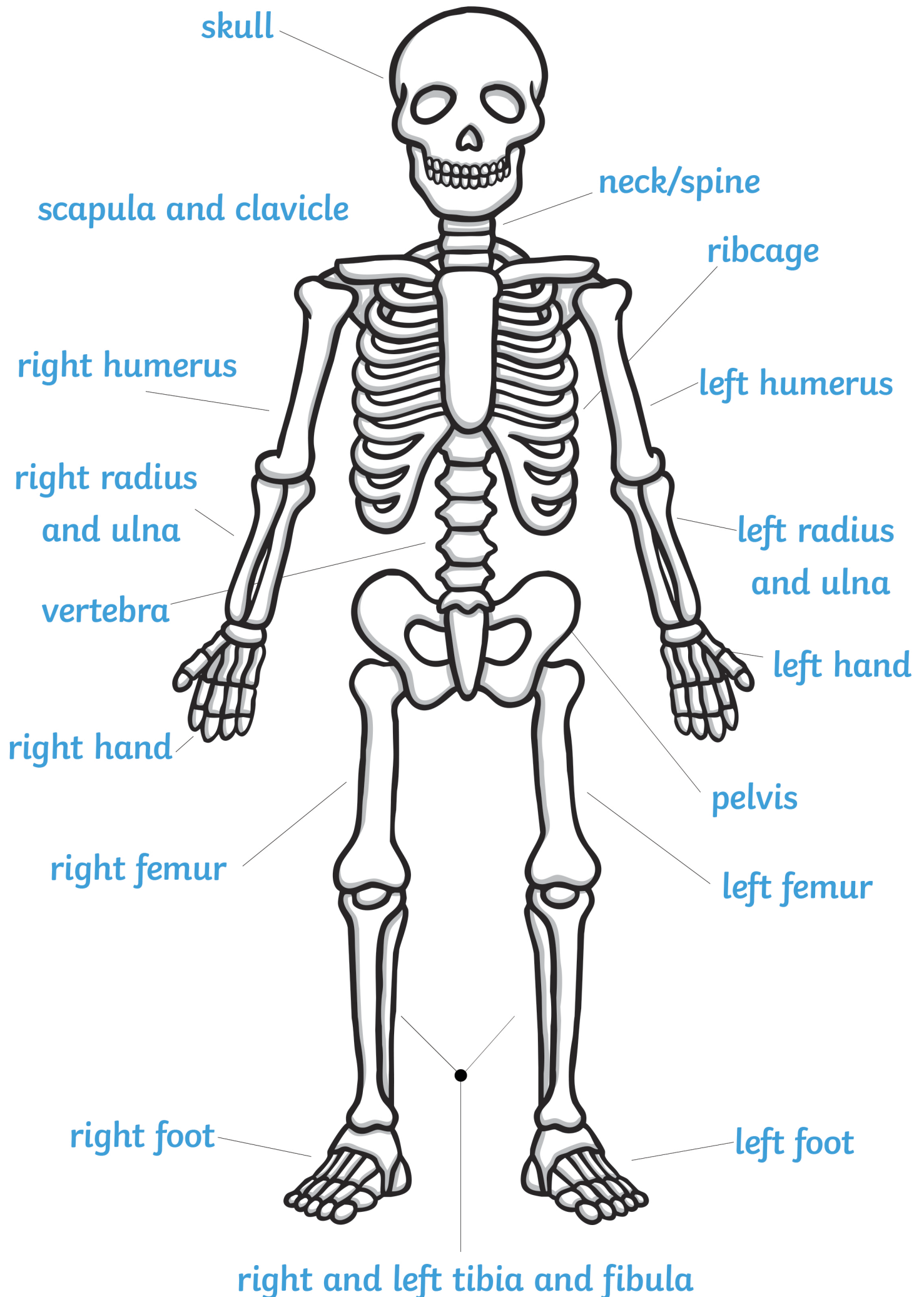




skull



neck/spine



right humerus



scapula and
clavicle



left radius and ulna



right radius and ulna



right
hand

left hand



left and right feet



ribcage

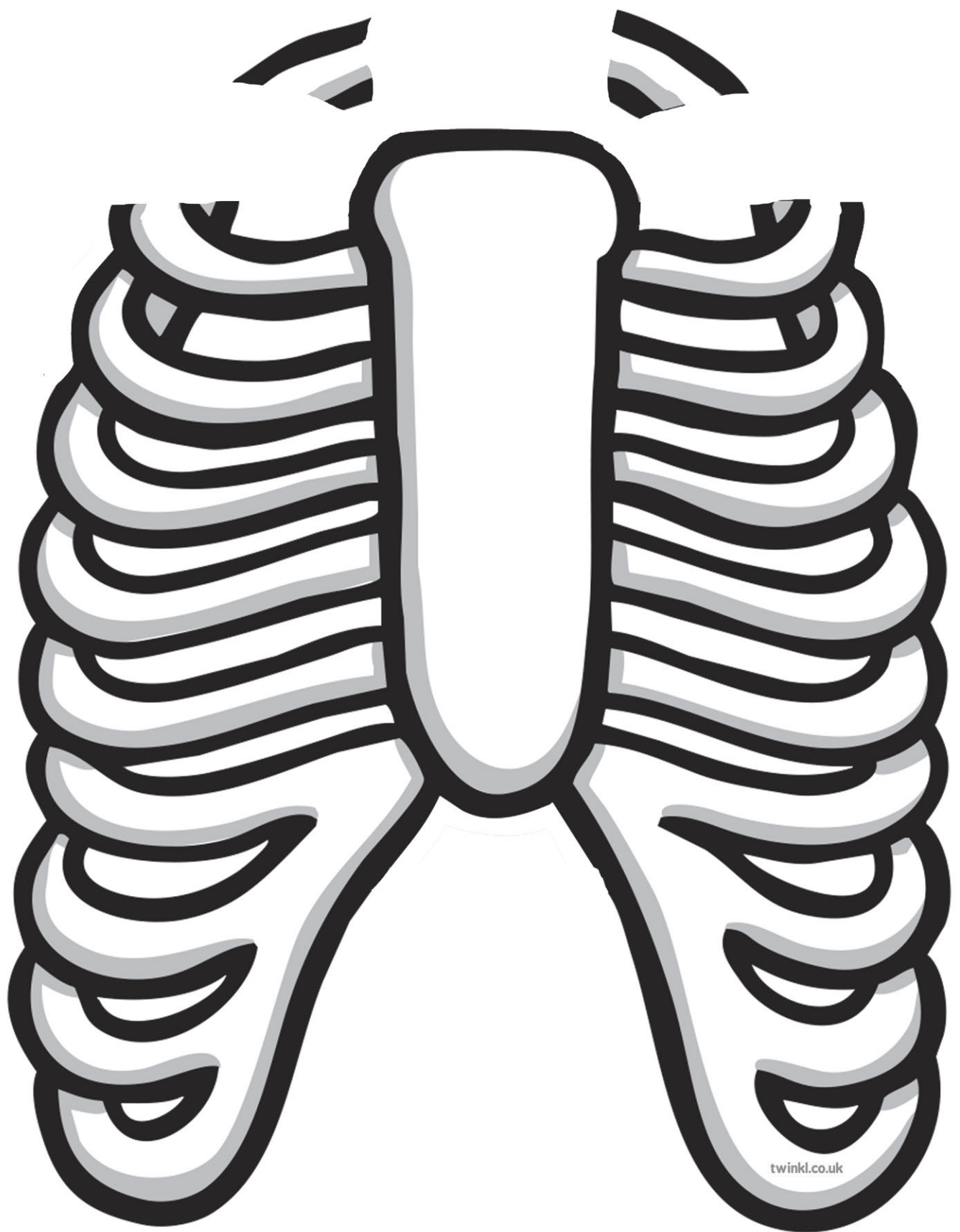

vertebra

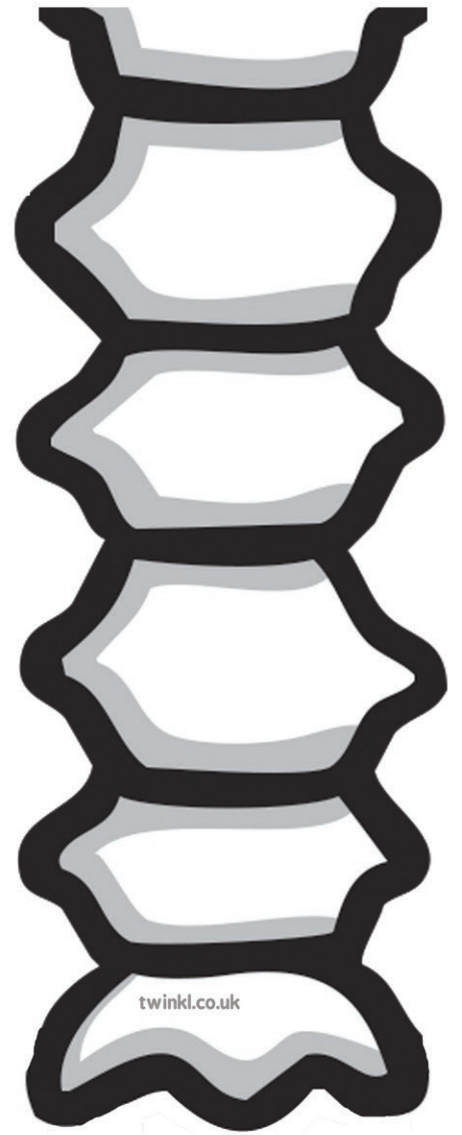

left humerus

left and right femur

twinkl.co.uk



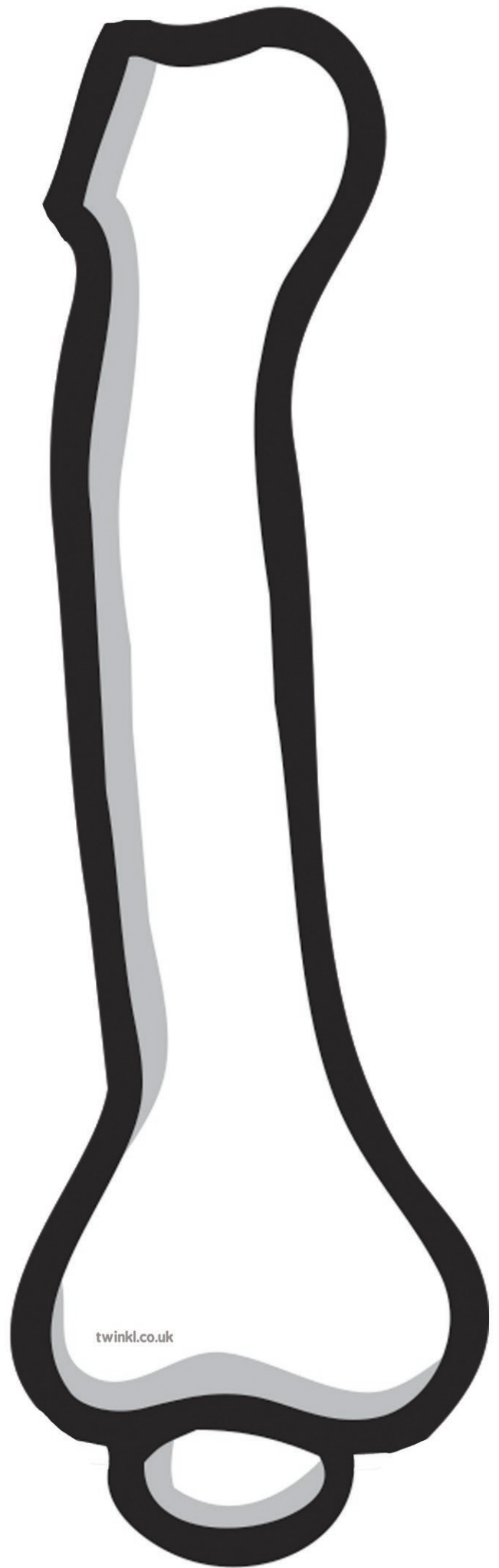

twinkl.co.uk

pelvis



[twinkl.co.uk](https://www.twinkl.co.uk)

right and left tibia and fibula

